Archives in Cancer Research ISSN 2254-6081 2016

Vol.4 No.4:111

DOI: 10.21767/2254-6081.1000111

Pitfalls on Nephrometry

Galtieri Otávio Cunha De Medeiros, Adriano De Araújo Lima and José Ricardo Cavalcanti Costa

Universidade Federal do Rio Grande do Norte, Brazil

Corresponding author: Galtieri Otávio Cunha De Medeiros, Radiology Technician at the Universidade Federal do Rio Grande do Norte, Brazil, Tel: 5584994245995; E-mail: galtieri_otavio@yahoo.com.br

Received: 31 August 2016; Accepted: 28 October 2016; Published: 31 October 2016

Citation: Medeiros GOC, Lima AA, Costa JR. Pitfalls on Nephrometry. Arch Can Res. 2016, 4: 4.

Abstract

Partial nephrectomy is preferable for the treatment of small renal tumors, because it spares the renal parenchima, avoiding a possible chronic nephropathy. During the preoperative evaluation of these patients, the nephrometry score is usually made. It is subject to multiple bias, which could lead to incorrect diagnosis. In this article, we expose the technical difficulties during the use of the nephrometry score.

This publication has the purpose to enlighten the technical questions regarding the realization of necessary measures for the nephrometry score, as well as anatomical variations and visualization modes, focusing on technical care to be taken to avoid false information which might impair the final scoring and, thus, the report.

Introduction

Nephrometry is a score used to stratify renal lesions into low, medium or high complexity, assisting the surgeon for the planning of conservative operations. Depending on the method of how the measures are made, we could generate a wrong score, limiting the reproductibility of the method **(Table 1 and Figure 1)**.

Materials and Methods

Images obtained by intravenous contrast enhanced computer tomography were utilized. The recommended protocol consists of unenhanced, arterial, nephrographic and excretory phases, after evaluation on at least two different perpendicular planes.

Results and Discussion

The nephrometry score is based on five parameters which characterize the anatomy of a solid renal mass. The term

Table 1 Nephrometry score system.

"RENAL" is utilized for better memorization of these parameters, as follow: "R" (ray): tumor's greatest diameter; "E": Endophytical/Exophytical properties of the tumor; "N": proximity of the tumor's deepest part to the renal collecting system (near); "A": Anterior (A)/Posterior (P); "L": Localization of the tumor and its relations to the polar lines. The suffix "x" is attributed to the tumor if its location is not well defined. An aditional "h" suffix is used to designate a hilar located tumor when there is contact with renal arteries or veins. Every component of the acronim, except for the letter "A", is scored in a scale from 1 to 3.

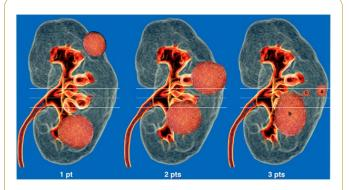

Figure 1 Illustration depicts scoring of the Location component of the score. Polar lines (Solid lines) and axial renal midline (dashed line) are depicted on each sagittal view of the kidney. Numbers below the image represent points attributed to each category of the tumor.

Best axis to analyze the renal mass

Since the axial renal axis differs from the axial human body axis, an inattentive measure and application of the renal nephrometry protocol could lead to an inaccurate result.

Best axis to analyze the renal mass and the differences between abdomen and kidney axial axis is shown in **Figures 2** and **3**.

	1 Pt	2 Pts	3 Pts
(R)adius (maximal diameter in cm)	≤ 4	>4 or <7	≥7
(E)xophytic/endophytic properties	≥ 50%	<50%	Entirely Endophytic
(N)earness of the tumors the collecting system or sinus (mm)	≥7	>4 or <7	≤ 4
(A)nterior/Posterior	No points given. Mass assigned a descriptor of a, p or x		
(L)ocation relative to the polar lines* Suffix "h" assigned if the tumor touches the main renal artery or vein	Entirely above the upper or below the lower polar line	Lesion crosses polar line	>50% of mass is across polar line (a) or mass crosses the axial renal midline (b) or mass is entirely between the polar lines (c)

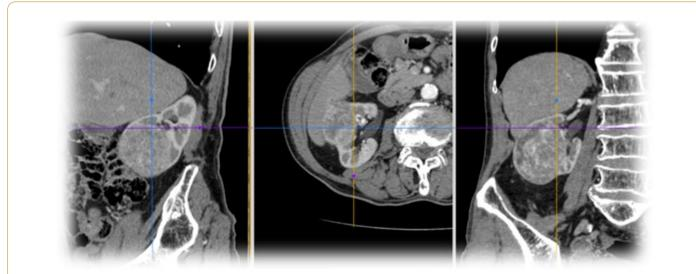

Figure 2 Sagittal, axial and coronal sections through the abdomen axis, in which a difficulty to demonstrate the renal pedicle on its coronal axis is observed.

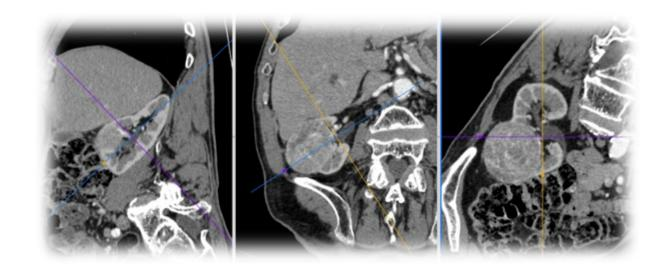

Figure 3 Sagittal, axial and coronal sections through the kidney axis, correlating precisely the renal mass with the polar lines. This is one of the necessary images for the nephrometry score.

The importance of the utilization of kidney related ortogonal planes is shown in **Figures 4-6.**

Vol.4 No.4:111

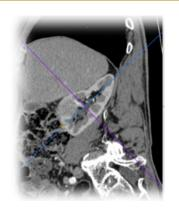

Figure 4 Axial section through the kidney hilum, serving as a reference for the drawing of a line used to define the antero-posterior relation.

Rendering), because depending on the slice width during the post processing analysis, its measures could be underestimated (Figures 7-9).

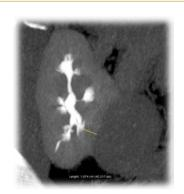

Figure 7 Section with thick MIP (76 mm) pointing a renal mass with a distance of 1 cm from the collecting system.

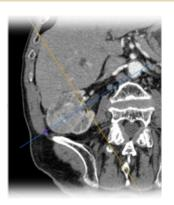

Figure 5 Axial section through the kidney lesion. Descriptor "A": = x.

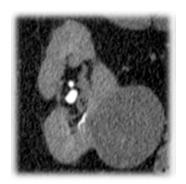

Figure 8 Close spatial relationship.

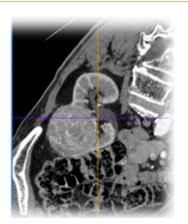

Figure 6 Abdominal axial section through the kidney lesion, leading the radiologist to a misinterpretation.

Multiplanar reconstruction visualization modes

During the evaluation of the renal mass, it is important to observe the visualization mode (MIP, MinIP, Average, Volume

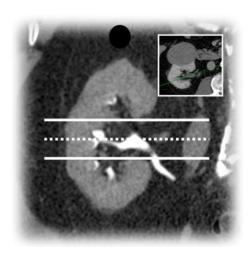

Figure 9 Image fusion on volume rendered average mode (unthicken slice), demonstrating more clearly the spatial relationship between the mass and the collecting system.

ISSN 2254-6081

Vol.4 No.4:111

Polar and anterior/posterior meso renal masses

There is a difficulty in the anterior/posterior characterization (Figures 4 and 5), which corresponds to the descriptor "A", that represents polar masses. There might be also a difficulty to correlate the mass with the polar lines (Figures 10 and 11), as assigned in the descriptor "L", in meso renal anterior or posterior masses. This problem is given by the fact that one couldn't visualize the kidney hilum (reference image) and the renal mass in one image only to use the nephrometry protocol.

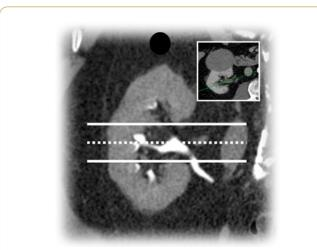

Figure 10 Oblique coronal section with the polar lines to determine the "L" descriptor.

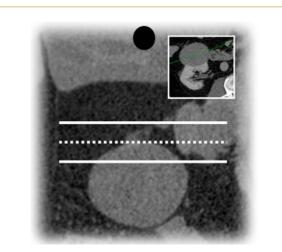

Figure 11 Oblique coronal section with the polar lines to determine the "L" descriptor.

The importance of the contrast enhanced phase

The administration of endovenous contrast media is recommended.

Two descriptors might be affected in this example: "R" -When the measure of the greatest diameter is made, an overestimation could easily be obtained in the unenhanced phase (Figure 12). During the evaluation of the enhanced phase (Figure 13), the close contact of the cyst (yellow arrow) with the mass (green arrow) can be perceived, since the contrast media gives a better definition of its limits. Another affected descriptor would be the "E" – after a line that represents the kidney contour (red arrow) is traced, a lesion that is < 50% exophytic (descriptor "E" = 1) during the unenhanced phase is noted (Figure 14).

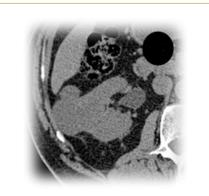

Figure 12 Unenhanced axial scan.

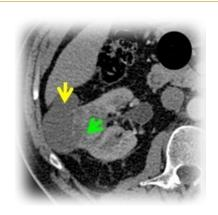

Figure 13 Enhanced axial scan.

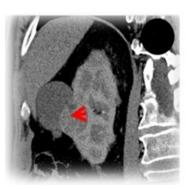

Figure 14 Enhanced coronal scan.

2016

Archives in Cancer Research ISSN 2254-6081

Vol.4 No.4:111

It is necessary that the images are acquired in a resolution good enough not to lose definition as the plane of study is changed, since there isn't a definitive plane for each descriptor, so every case should be evaluated on a single and individual basis. The use of MPR on swivel mode is suggested with the central point laying on the renal mass, and also the documentation of images in Volume Rendering (VR) that aids to correlate the mass, specially the polar lines (Figure 15).

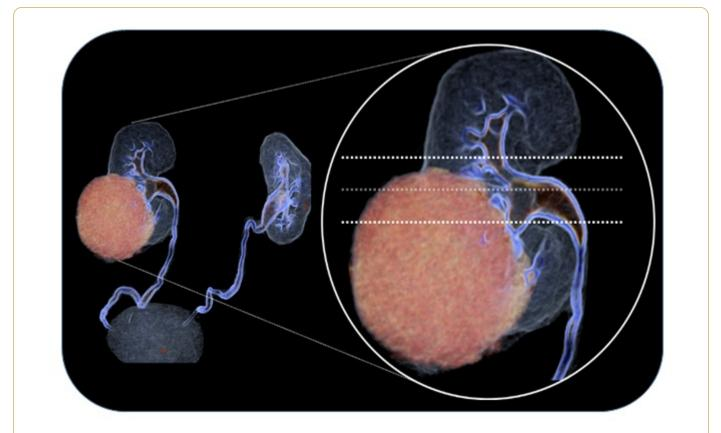

Figure 15 Fusion of 2 volumes on VR technique with different presets. One of them was dedicated to evidence the mass. On the other, we applied the transparence mode to avoid volume overlap.

Final result/documentation of the nephrometry score is seen in **Figure 16**.

2016

Vol.4 No.4:111

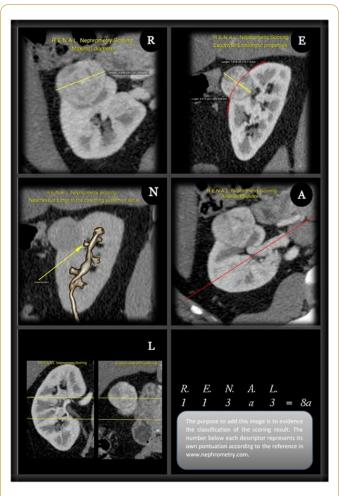

Figure 16 Layout suggestion of documentation of the measures. Descriptor "R"- Greatest diameter of the mass. Score = 1; Descriptor "E"- Relation Exophytic/Endophytic. Score = 1; Descriptor "N"- Relation with the collecting system. Score = 3; Descriptor "A"- Anterior/Posterior Relation. Classification = a.

Conclusion

Since its implementation, the R.E.N.A.L scoring system has been used to supply pre-nephrectomy information, predicting results in the long run [1-5].

Given the importance of the application of the nephrometry scoring system in the radiologist report, the responsible subject of these reconstructions has a fundamental role on the contribution to a more reliable report and should be careful not to induce a false diagnosis.

References

- 1. Parsons RB, Canter D, Kutikov A, Uzzo RG (2012) The R.E.N.A.L nephrometry scoring system: The radiologist's perspective. AJR Am J Roentgenol. Setembro de 199: 355–359.
- Kutikov A, Uzzo RG (2009) The R.E.N.A.L nephrometry score: A comprehensive standardized system for quantitating renal tumor size, location and depth. J Urol. Setembro de 182: 844– 853.
- Schmit GD, Thompson RH, Kurup AN, Weisbrod AJ, Boorjian SA, et al. (2013) Usefulness of R.E.N.A.L nephrometry scoring system for predicting outcomes and complications of percutaneous ablation of 751 renal tumors. J Urol. Janeiro de 189: 30–35.
- Canter D, Kutikov A, Manley B, Egleston B, Simhan J, et al. (2011) Utility of the R.E.N.A.L nephrometry scoring system in objectifying treatment decision-making of the enhancing renal mass. Urology. Novembro de 78: 1089–1094.
- R.E.N.A.L Nephrometry Scoring System (2016) [homepage da internet]. Disponível em: http://nephrometry.com>. Acesso em 10 mar 2016.